A Diagnostic Challenge:

Cervical Spine Injuries in Children

University of Michigan
Program for Injury Research and Education

Crash Scenario



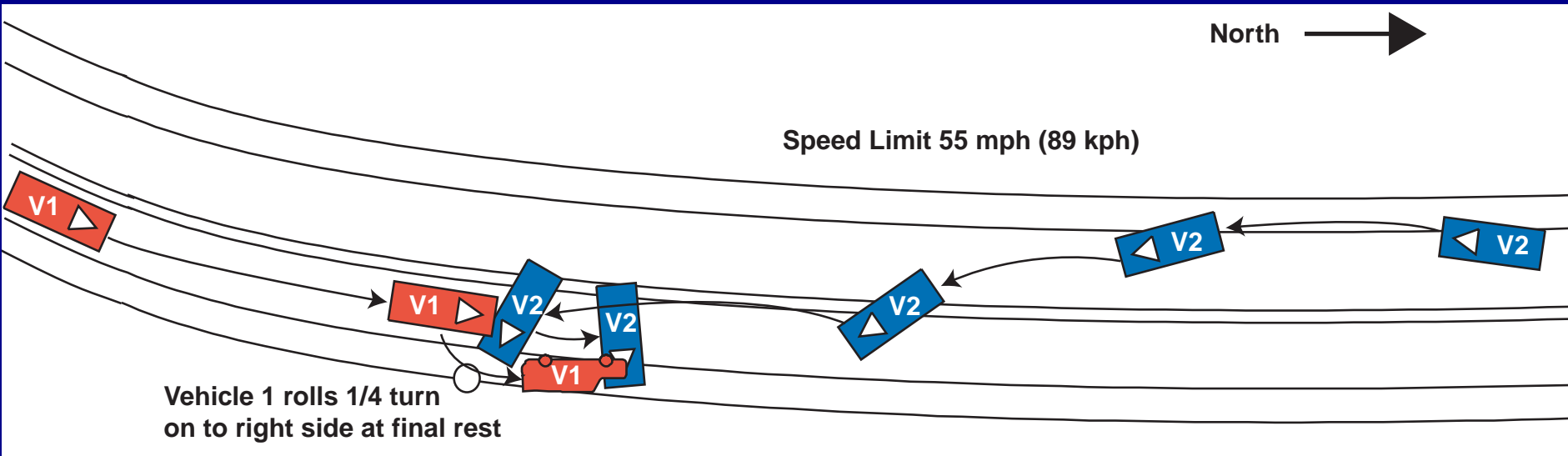

- 1994 Ford Explorer, 4 x 4, SUV vs 1995 Ford Assembled vehicle (1993 Ford Probe body)
- Daylight, rain, wet asphalt roadway
- Driver of V2 lost control of vehicle, entered a Counter Clockwise (CCW) yaw, crossed centerline and into path of V1
- Front of V1 struck the right-side of V2 in a T-type configuration
- V2 rapidly rotates CCW around V2 causing secondary side-slap
- V1 rolls on quarter turn onto right side
- Four occupants of V1
- Driver is lone occupant of V2, partially ejected, fatally injured

Crash Scene

Roadway Overview



Case Vehicle - 1994 Ford Explorer



Case vehicle as found in the tow yard - representative of FRP



Case Vehicle - 1994 Ford Explorer



Case Vehicle - 1994 Ford Explorer

Impact #1



CDC :	12-FDEW-3
Direct damage length:	157 cm
Max Crush:	49 cm
PDOF:	350 degrees
Severity:	28 mph ΔV

- 28 longitudinal
5 lateral

Case Vehicle - 1994 Ford Explorer

Impact #2



CDCs :

Direct damage length:

Max Crush:

PDOF:

Severity:

09-LYAW-3

214 cm

10 cm

270 degrees

6 mph ΔV

**0 longitudinal
+6 lateral**

Case Vehicle - 1994 Ford Explorer



Impact #3

CDCs :

Direct damage length:

Max Crush:

PDOF:

Severity:

00-RDA0-2

409 cm

less than 1 cm

non-horizontal

minor

Vehicle 2 - 1993-95 Ford Probe



Impact #1

CDC :	12-RDAW-5
Direct damage length:	310 cm
Max Crush:	98 cm
PDOF:	70 degrees
Severity:	40 mph ΔV

-14 longitudinal
- 38 lateral

Case Vehicle - 1994 Ford Explorer

Driver

Non-case occupant

37-year-old female

5 ft 2 in tall

110 lb

**3-point manual belt
worn**

**contusion mid forehead,
contusion around right
eye, and contusion left
forearm, bloody nose**



Case Occupant A

- left rear
- 3-year-old male
- 3 ft 3 in tall
- 33 lb
- 3-point manual belt worn with shoulder belt behind back
- No intrusions

Left Rear - 1994 Ford Explorer



Left Rear - 1994 Ford Explorer



Left Rear - 1994 Ford Explorer



Left Rear - 1994 Ford Explorer



Case Occupant B

- right rear
- 6-year-old male
- 4 ft tall
- 50 lb
- 3-point manual belt worn with shoulder belt behind back
- No intrusions

Right Rear - 1994 Ford Explorer



Right Rear - 1994 Ford Explorer



Right Rear - 1994 Ford Explorer



Case Occupant C

- Right front
- 7-year-old female
- 4 ft 1 in tall
- 75 lb
- 3-point manual belt worn
- Intrusions
 - Toe pan 9 cm to rear
 - Floor pan 11 cm up

Right Front - 1994 Ford Explorer



Right Front - 1994 Ford Explorer



Occult Injuries

Worst case scenario

- Injury not clinically apparent by exam.
- Patient unable to communicate.
- Injury difficult to diagnose.
 - Anatomic variation due to developmental changes or senescence.
 - Technically difficult to image.
- Severe (potentially preventable) consequences.

Medical Summary

A: Left rear

B: Right rear

C: Right front

Case Occupant A

- Left rear
- 3-year-old male
- 100 cm (3' 3")
- 15 kg (33 lb)
- 3-point manual belt worn with shoulder belt behind back

A: 3 year old Left Rear Passenger



A: 3 year old Left Rear Passenger



A: 3 year old Left Rear Passenger

Injury	AIS	Contact Area
Small bowel perforation	3	Lap belt
Mesenteric hematoma	2	Lap belt
Bilateral iliac wing fractures	2, 2	Lap belt

A: 3 year old Left Rear Passenger



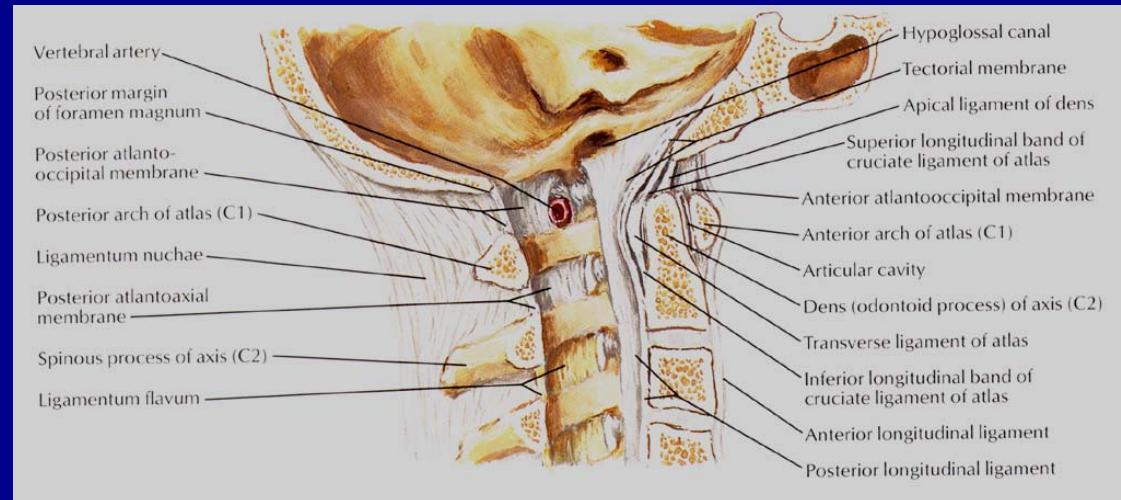

Medical images removed to protect patient confidentiality

A: 3 year old Left Rear Passenger

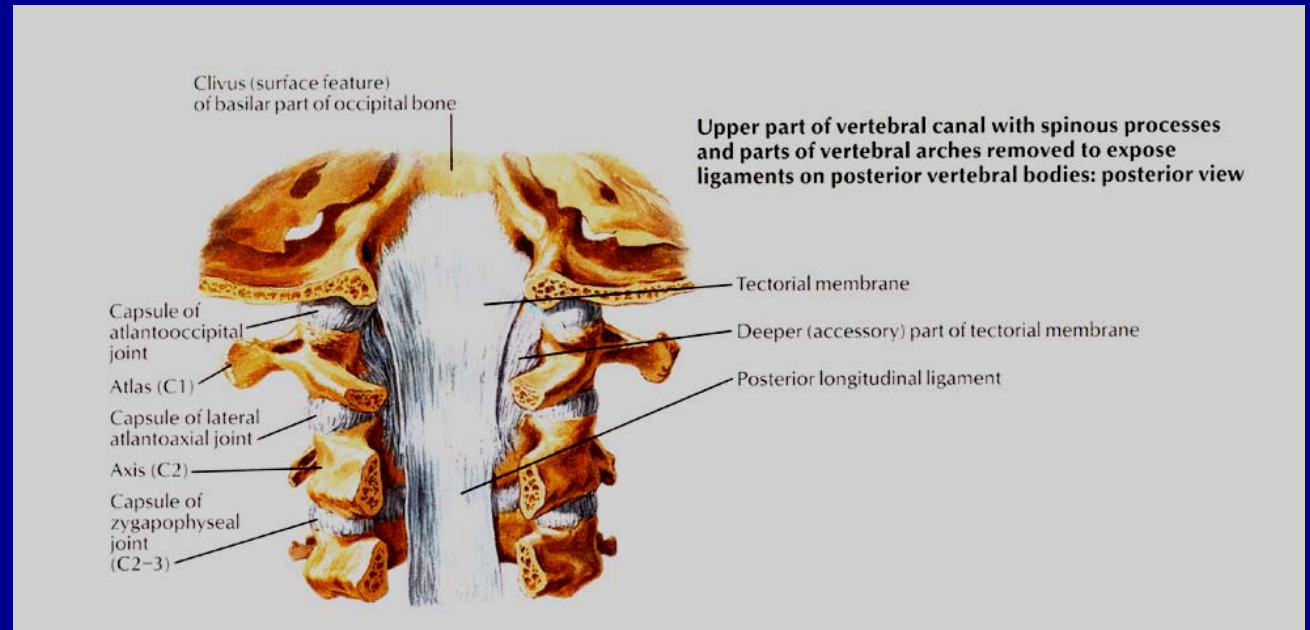

Medical images removed to protect patient confidentiality

Child \neq Small Adult

We all know that early childhood is a time of rapid changes. From the crash perspective, it is critical to keep in mind that children are not scaled down versions of adults. For instance, in the following slide, one can see that the head is proportionately much larger in the infant and young child. Normal body proportions are not reached until approximately 10 years of age.

Child \neq Small Adult



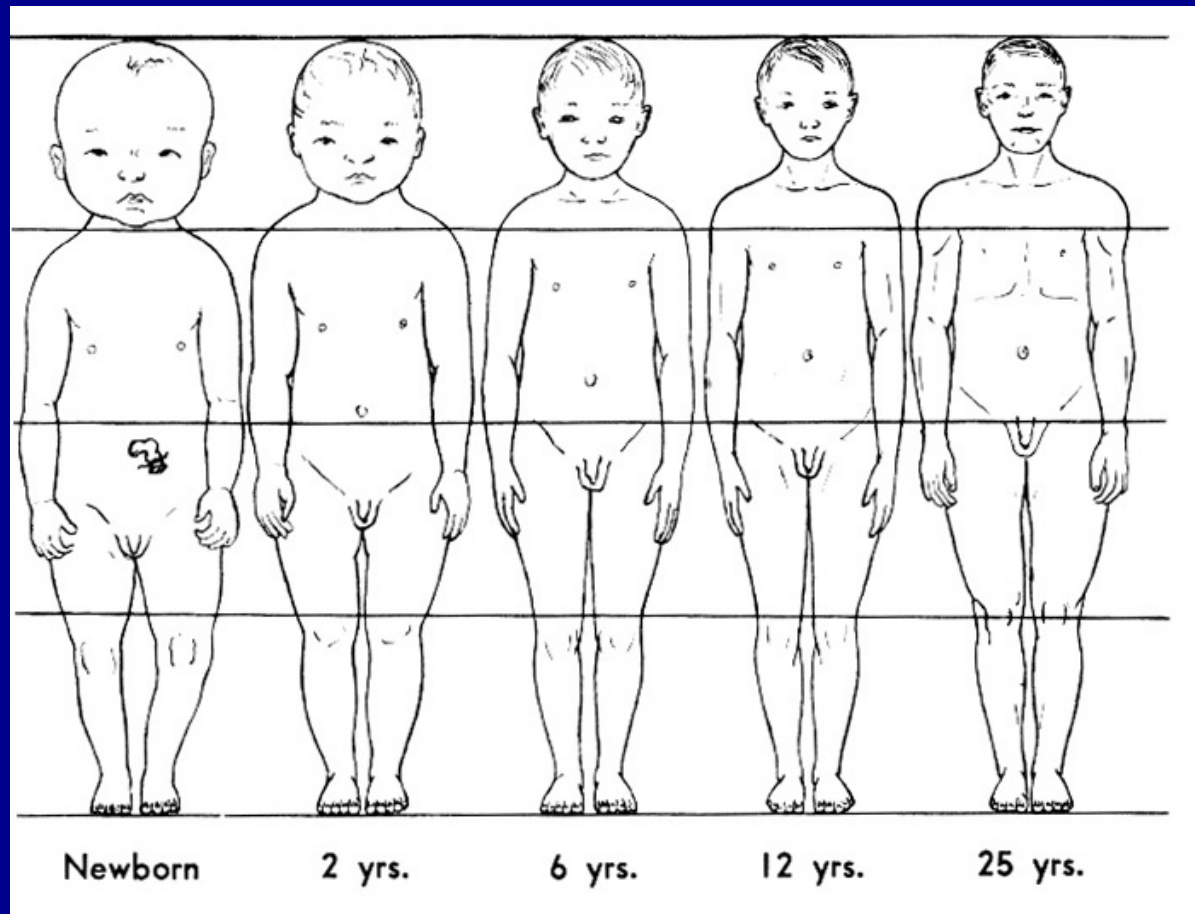

A Child's Neck is Under-developed

This problem is worsened from the crash injury standpoint by the fact that an under-developed neck supports an oversized head. As shown in the following slide, the vertebrae of the neck are much weaker than in the adult, often containing cartilage that has not hardened into bone. The muscles of the neck are weak and under-developed, you see this yourself with young infants who can't hold up their heads. The ligaments binding the vertebrae together are also loose to accommodate growth. In a crash, a large amount of stress is placed on the under-developed neck and injuries can result.

A Child's Neck is Under-developed

Right Lateral Views of the Newborn Infant and the Adult

Reconstructed to the Same Total (Crown-heel) Height or Stature

A. The Skeleton



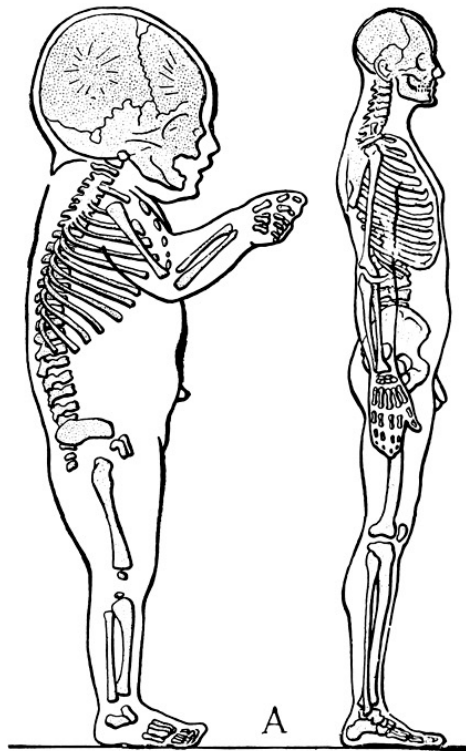

B. The Musculature, Subcutaneous Tissue and Skin



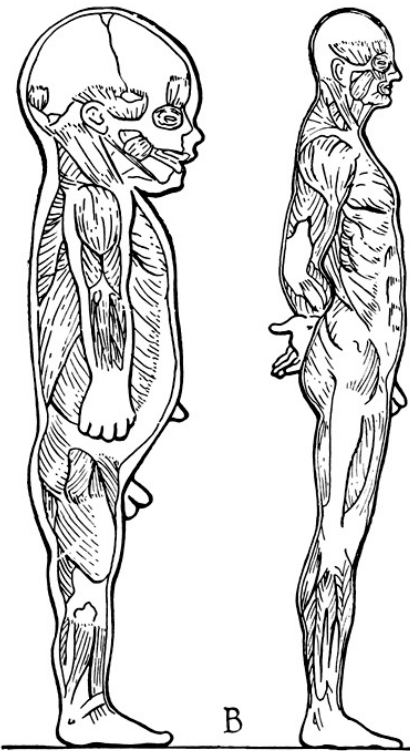

C. The Major Visceral Mass and the Central Nervous System



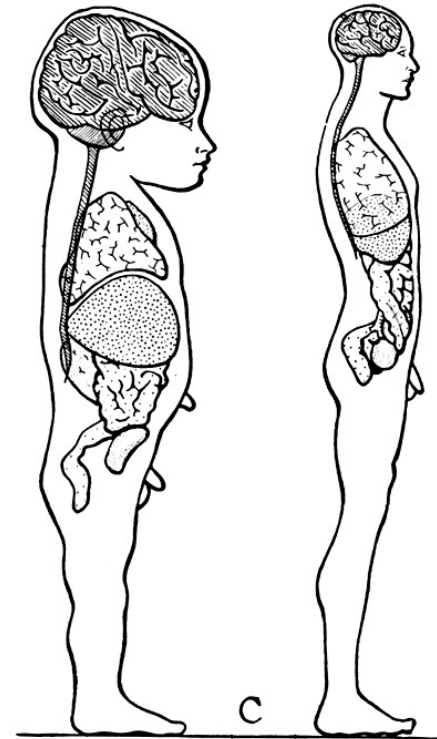

A: 3 year old Left Rear Passenger

Injury	AIS	Contact Area
Small bowel perforation	3	Lap belt
Mesenteric hematoma	2	Lap belt
Bilateral iliac wing fractures	2, 2	Lap belt
A-O dissociation	2	Non-contact

Case Occupant B

- **Right rear**
- **6-year-old male**
- **122 cm (4')**
- **23 kg (50 lb)**
- **3-point manual belt worn with shoulder belt behind back**

B: 6 year old Right Rear Passenger



B: 6 year old Right Rear Passenger



B: 6 year old Right Rear Passenger



B: 6 year old Right Rear Passenger

Injury	AIS	Contact Area
Small bowel devascularization x 2	4	Lap belt
Right frontal bone fracture	3	Right front seat back frame
Right frontal lobe contusion	3	Right front seat back frame
Right subarachnoid hemorrhage	3	Right front seat back frame
Colon perforation	3	Lap belt
L2-3 spinous process avulsion fractures	2, 2	Flexion around lap belt
L4 vertebral body fracture	2	Flexion around lap belt

B: 6 year old Right Rear Passenger



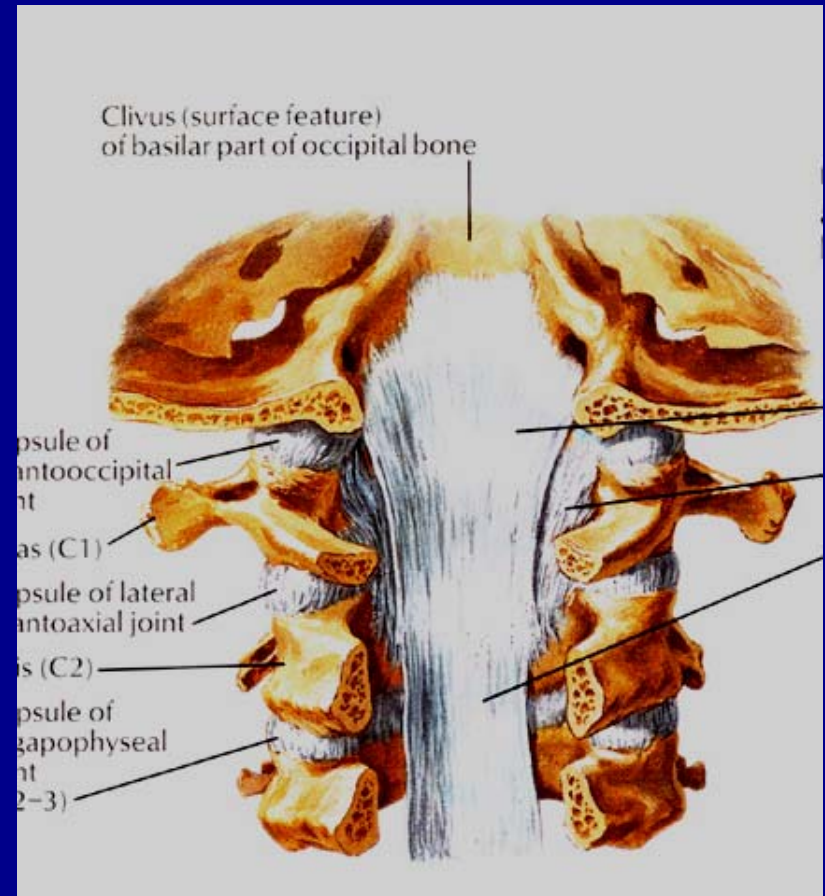

Medical images removed to protect
patient confidentiality

B: 6 year old Right Rear Passenger



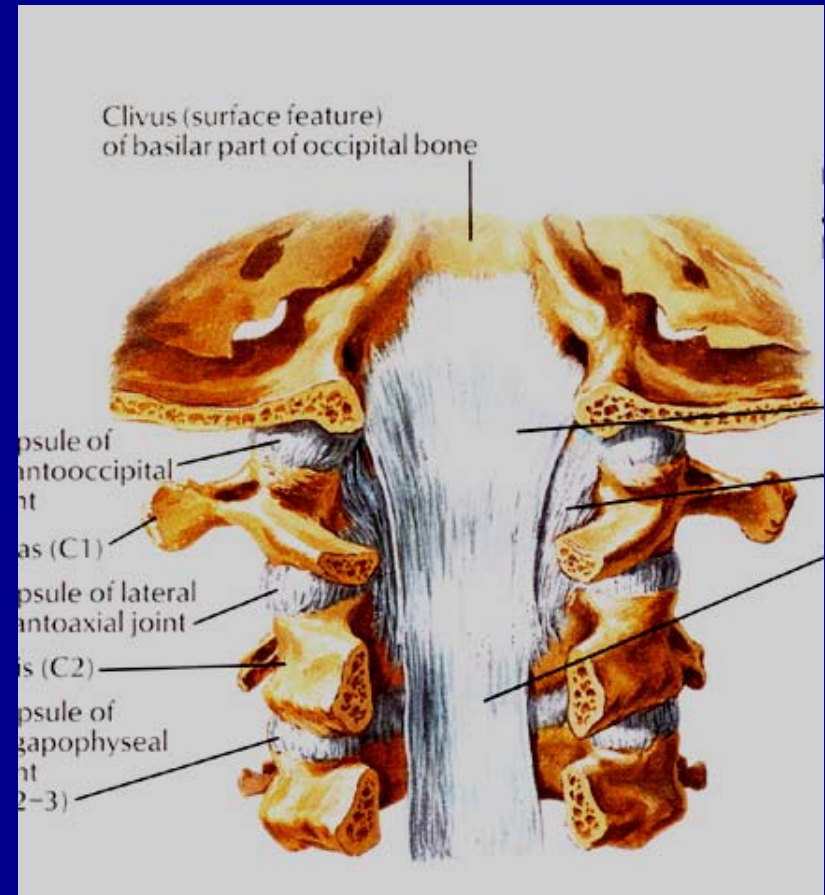

Medical images removed to protect
patient confidentiality

B: 6 year old Right Rear Passenger



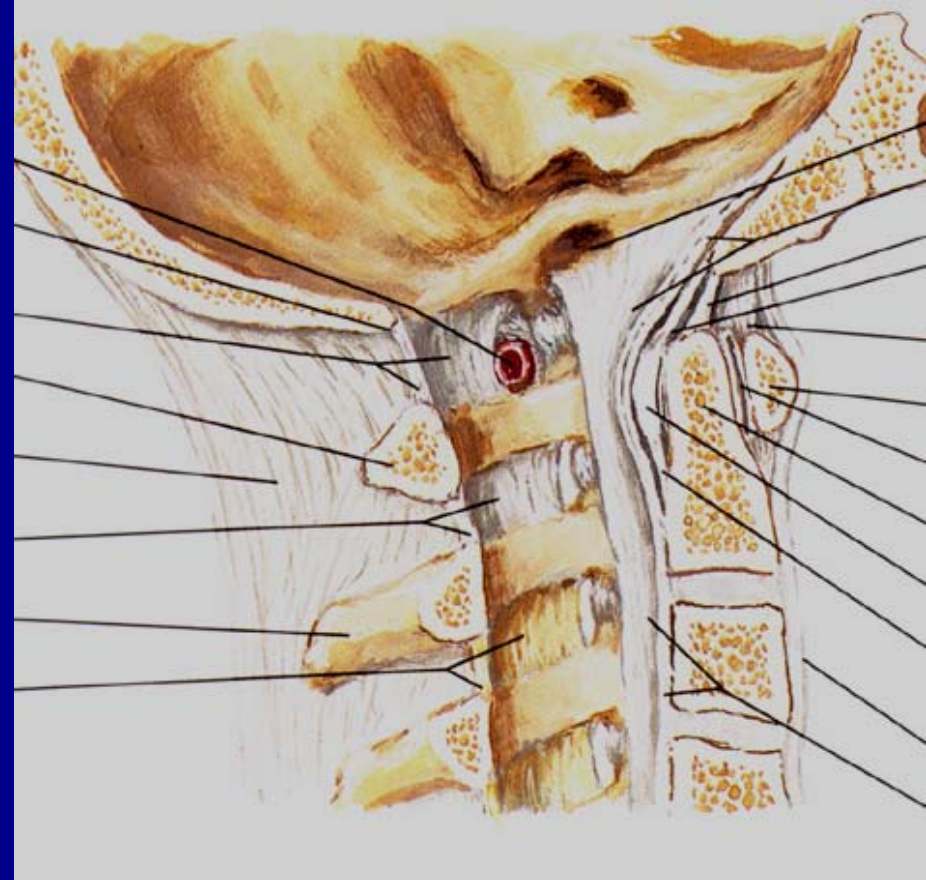

Medical images removed to protect patient confidentiality

B: 6 year old Right Rear Passenger

Injury	AIS	Contact Area
Small bowel devascularization x 2	4	Lap belt
Right frontal bone fracture	3	Right front seat back frame
Right frontal lobe contusion	3	Right front seat back frame
Right subarachnoid hemorrhage	3	Right front seat back frame
Colon perforation	3	Lap belt
L2-3 spinous process avulsion fractures	2, 2	Flexion around lap belt
L4 vertebral body fracture	2	Flexion around lap belt
A-O dissociation	2	Non-contact

Case Occupant C

- Right front
- 7-year-old female
- 124 cm (4' 1")
- 35 kg (75 lb)
- 3-point manual belt worn

C: 7 year old Right Front Passenger



floor pan = 11 cm upward

toe pan = 9 cm rearward

C: 7 year old Right Front Passenger



C: 7 year old Right Front Passenger

Injury	ALS	Contact Area
Bilateral pulmonary contusions	4	Shoulder belt
Left #2-6 anterior-lateral rib fractures	3	Shoulder belt

C: 7 year old Right Front Passenger



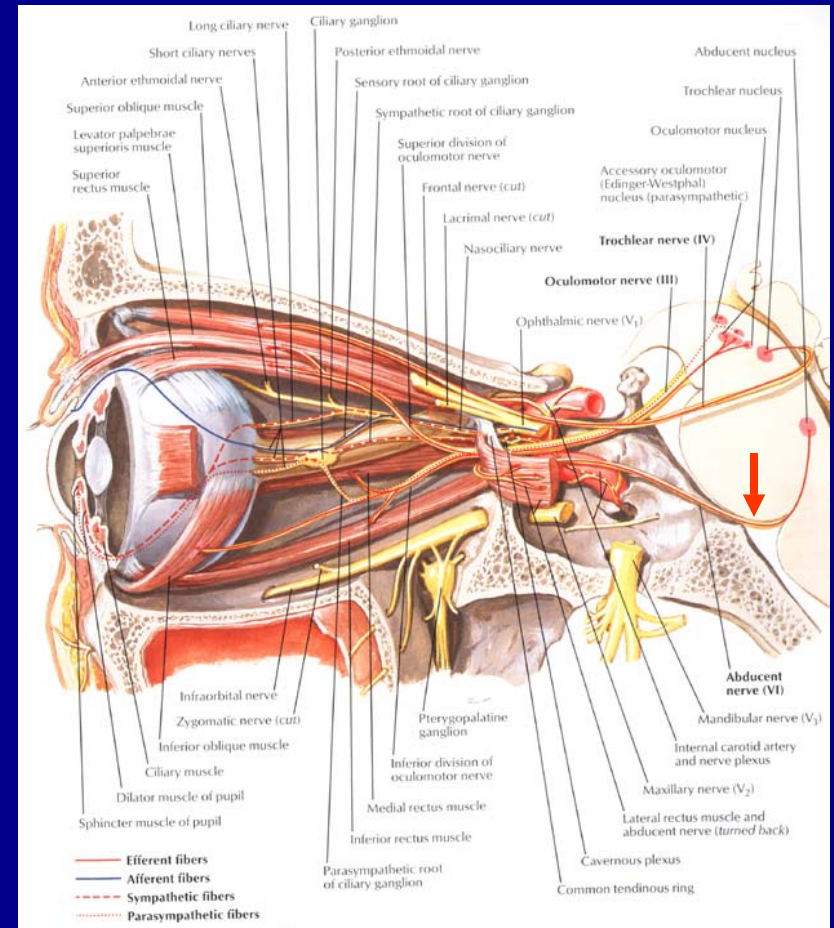

Medical information removed to
protect patient confidentiality

C: 7 year old Right Front Passenger

Injury	AIS	Contact Area
Bilateral pulmonary contusions	4	Shoulder belt
Left #2-6 anterior-lateral rib fractures	3	Shoulder belt
A-O dissociation	2	Non-contact

Summary

- **Pediatric cervical spine injuries**
 - Are often occult.
 - Can be difficult to diagnose.
- **These cases**
 - Illustrate the age dependence of injury tolerance.
 - No spinal cord injury – VERY unusual.
 - At threshold of neck injury tolerance.
 - Good documentation, multi-modal 3D data
.....modeling?

MADYMO Model : Assessment of Occupant Kinematics

- **MADYMO model** based on actual vehicle
- **Vehicle Environment (internal geometry)** obtained from previous simulations
- **Crash Pulse** obtained from NHTSA FMVSS 208 compliance test (30mph)
- **Occupants simulated** using Hybrid III 6 year old models for right rear and right front, Hybrid III 3 year old model for left rear
- **Finite Element Seat Belts** created to emulate reported belt conditions for 3 children in vehicle

Model Assumptions

- **Seat Belt Mounting Points** based on actual vehicle
- **Seat, Belt, Contact properties** obtained from other models
- **Belt Usage** as reported in CIREN case file (shoulder belt behind back of rear passengers)
- **Crash Pulse** applied at 12:00
- **Passengers Seated** normally, legs together, facing forward, upright except right rear, for which other positions were investigated
- **Belt Slack and Seating** conditions for right rear occupant varied to investigate head contact

Comparison of Case Occupants to Dummy Models

	Age	Height	Weight
Vehicle Occupants	3 years	100 cm	15 kg
	6 years	122 cm	23 kg
	7 years	124 cm	35 kg
Hybrid3 Dummies	3 years	94.5 cm	15 kg
	6 years	114 cm	23 kg

Neck Injury (Hybrid III ATDs)

